

RESEARCH

Open Access



# Prognostic factors for the long term outcome after surgical celiac artery decompression in MALS

Anna Woestemeier<sup>1\*</sup>  , Alexander Semaan<sup>1</sup>, Andreas Block<sup>1</sup>, Jan Arensmeyer<sup>1</sup>, Jonas Dohmen<sup>1</sup>, Alexander Kania<sup>1</sup>, Frauke Verrel<sup>1</sup>, Martin Mücke<sup>2,3</sup>, Jörg C. Kalff<sup>1</sup> and Philipp Lingohr<sup>1</sup>

## Abstract

**Background** The median arcuate ligament syndrome (MALS) is a rare disease caused by compression of the celiac artery (ORPHA: 293208). Surgical treatment of MALS aims to restore normal celiac blood flow by laparoscopic celiac artery decompression. However, surgical success rates vary widely between patients, therefore adequate selection of patients is essential to improve surgical outcome. Symptoms of MALS might also overlap with other chronic multi-system disorders such as mast cell activation syndrome (MCAS). So far, no clinical or radiological parameter was found to be predictive of the postoperative outcome. We, therefore, aim to study preclinical parameters in one of the largest MALS cohorts with the focus to identify patients that would benefit from surgical MAL release.

**Results** By analyzing 20 MALS patients that underwent surgical celiac artery decompression, we found 60% of patients (12/20) had a postoperative relief of their symptoms and a simultaneous decrease of analgetic use. No demographic, radiologic or operative parameter was able to predict postoperative symptom relief. However, mast cell activation syndrome correlated significantly ( $p=0.04$ ) with persistent symptoms after the operation.

**Conclusions** Overall, laparoscopic MAL release can provide immediate symptomatic relief. Despite the missing predictive value of demographic and imaging data, our data show a correlation between persistent symptoms and a co-existing mast cell activation syndrome. This suggests that MCAS symptoms might be interpreted as MALS symptoms in the presence of celiac artery stenosis and therefore surgical treatment should be evaluated carefully. Overall, the selection of patients who are most likely to respond to surgical MAL release may best be accomplished by an interdisciplinary team of gastroenterologists, radiologists and surgeons.

**Keywords** Median arcuate ligament syndrome, Dunbar syndrome, Celiac artery compression syndrome, Mast cell activation syndrome, CT angiography, Vascular compression

## Introduction

Median arcuate ligament syndrome (MALS), also known as celiac artery compression syndrome, results from the extrinsic compression of the coeliac trunk by fibers of the median arcuate ligament [1]. The vascular compression causes nonspecific symptoms including nausea, vomiting, weight loss and postprandial epigastric pain. This rare syndrome (ORPHA: 293208) was first described in the early 1970s by Harjola and Dunbar who also reported

\*Correspondence:

Anna Woestemeier  
[anna.woestemeier@ukbonn.de](mailto:anna.woestemeier@ukbonn.de)

<sup>1</sup> Department for General, Visceral, Thoracic and Vascular Surgery, University Hospital of Bonn, Bonn, Germany

<sup>2</sup> Institute for Digitalization and General Medicine, University Hospital Aachen, Aachen, Germany

<sup>3</sup> Center for Rare Diseases Aachen (ZSEA), University Hospital Aachen, Aachen, Germany



© The Author(s) 2023. **Open Access** This article is licensed under a Creative Commons Attribution 4.0 International License, which permits use, sharing, adaptation, distribution and reproduction in any medium or format, as long as you give appropriate credit to the original author(s) and the source, provide a link to the Creative Commons licence, and indicate if changes were made. The images or other third party material in this article are included in the article's Creative Commons licence, unless indicated otherwise in a credit line to the material. If material is not included in the article's Creative Commons licence and your intended use is not permitted by statutory regulation or exceeds the permitted use, you will need to obtain permission directly from the copyright holder. To view a copy of this licence, visit <http://creativecommons.org/licenses/by/4.0/>. The Creative Commons Public Domain Dedication waiver (<http://creativecommons.org/publicdomain/zero/1.0/>) applies to the data made available in this article, unless otherwise stated in a credit line to the data.

the first case series involving surgical treatment of MALS [2, 3].

Pathophysiology of MALS is incompletely understood but may be related to both ischemic and neuropathic mechanisms. Increased demand for blood flow through a compressed celiac artery leads to foregut ischemia resulting in epigastric pain, although development of collateral vessels usually prevents the development of ischemia [4]. The neuropathic component may result from a combination of chronic compression and overstimulation of the celiac ganglion. This neuropathic compression is thought to lead to direct irritation of sympathetic pain fibers and splanchnic vasoconstriction and ischemia [5, 6].

MALS diagnostic workup is not standardized due to its rare occurrence leading to long latency periods in most patients. Usually more common causes are excluded by a myriad of (invasive) procedures including esophagogastroduodenoscopy, colonoscopy and cross sectional imaging [4, 7]. Symptoms of MALS might also overlap those of mast cell activation syndrome (MCAS). MCAS, a variant of primary mast cell activation diseases, is a clinically heterogeneous disease, whose pathology and etiology is still not understood. Consequently, this leads to difficulty in determining an accurate diagnostic process. According to current knowledge, MCAS is most likely the result of a variety of possible mutations. For instance, mutations in kinases, receptors and proteins of signal transduction inducing pathologically activated mast cells in different organ systems [8]. In contrast to systemic mastocytosis, an activating KIT point mutation in codon 816 is absent [9].

MCAS symptoms occur episodically with subsequent remission and, as the disease progresses, symptom-free intervals often become shorter. Depending on the organ system affected, the symptoms can vary and resemble those of systemic mastocytosis [8]. The MCAS symptoms may include sudden onset of tachycardia, hypotensive syncope, dizziness, flushing, urticaria, angioedema, pruritus, abdominal cramps, nausea, vomiting, diarrhea, rhinorrhea, sneezing, wheezing, impaired concentration, fatigue as well as inflammation of the mucosa of the gastrointestinal tract and the respiratory tract [8, 10]. The combination of several of these listed symptoms occurring in different organ systems indicates the presence of MCAS [10]. Gastrointestinal symptoms are frequently reported by these patients and are often mistaken by physicians as functional gastrointestinal disorders. This syndrome can be diagnosed by medical history and certain biomarkers and has so far never been described in the context of MALS [11, 12].

For the diagnosis of MALS, it is crucial to understand that radiological diagnosis of MALS does not correlate with MALS specific symptoms. Celiac artery stenosis

is reported population-wide in up to 6.7% and remains asymptomatic in the vast majority of patients [13].

The European Society for Vascular Surgery (ESVS) clinical practice guidelines recommends dynamic duplex abdominal ultrasonography (DUS) as primary screening method to diagnose MALS. Stenosis is respiratory-dependent and becomes more obvious with deep expiration, accordingly respiratory maneuvers are needed for diagnosis. DUS-based diagnostic criteria have been defined in several studies and include peak systolic velocity (PSV) >200 cm/s and end-diastolic velocity (EDV) >55 cm/s [14, 15]. The classic 'hook-like' downward displacement followed by a dilatation of the celiac artery is also a typical finding [14]. CT angiography (CTA) in deep expiration with 3D reformatting is the gold standard of MALS diagnosis and has an excellent sensitivity and specificity of 96% and 94%, respectively [14, 16]. Furthermore, mesenteric ischemia can be detected by gastric exercise tonometry (GET) and gastroscopy assisted laser doppler flowmetry combined with visible light spectroscopy [17, 18].

Laparoscopic celiac artery decompression has become increasingly accepted as standard surgical management in MALS. This technique aims to restore normal celiac blood flow in symptomatic patients. Though surgical success rates vary widely between 50 and 86% [19, 20]. Some authors have even suggested that no DUS or CTA parameter are able to predict clinical response [21]. In addition to surgical treatment, percutaneous transluminal angioplasty (PTA) has proven as useful therapy after surgical decompression of the celiac artery, if flow abnormalities persist postoperatively. In comparison, success rate of solemn PTA therapy in MALS has been poor which might be explained by the sustained extrinsic pressure on the celiac artery [20].

Several authors have confirmed that adequate selection of patients is the most important factor to improve surgical treatment outcome in MALS. However, preclinical criteria to identify patients who are likely to benefit from surgery do not exist. Therefore, we wanted to analyze our single center experience in one of the largest MALS cohorts accompanied by long-term results in 20 patients. The primary aim of this study is to define preclinical parameters to distinguish patients that would benefit from surgical release.

## Materials and methods

### Diagnostic workup

20 patients diagnosed with MALS were retrospectively enrolled in this single-center study. All patients underwent surgery at the University Hospital Bonn between 2016 and 2021. Patients were routinely followed-up at least every year. The study was conducted in accordance

with the Declaration of Helsinki Ethical Principles, Good Clinical Practices and approved by the hospitals data protection officer.

Standard clinical and diagnostic parameters were analyzed including age, gender, preoperative body mass index (BMI), comorbidities, duration of the procedure, length of hospital stay, perioperative complications. Besides, radiologic data like peak preoperative and postoperative celiac artery velocities on DUS during both inspiratory and expiratory phase were measured. Additionally, the narrowest diameter of the celiac artery was also recorded on CTA.

### Diagnostic evaluation

All patients received a celiac axis DUS and CTA preoperatively and were postoperatively reevaluated with a second celiac axis DUS (Fig. 1). All ultrasound examinations were performed by board certified vascular surgeons.

In all patients, general gastrointestinal disorders were ruled out and the treatment was discussed in an interdisciplinary meeting with gastroenterologists, radiologists and surgeons. However, MCAS was not considered an exclusion criteria. DUS with peak celiac artery velocities >200 cm/s was considered diagnostic for MALS. CTA criteria include specific imaging findings of celiac artery stenosis, such as focal celiac artery stenosis or

demonstration of the characteristic hooklike morphology of the celiac artery.

### Operative technique

In the beginning of all operations, other intraabdominal pathologies were excluded by laparoscopy. The gastrohepatic ligament was divided to facilitate the identification of the right and left crus of the diaphragm. The stomach was retracted, exposing the anterior surface of the aorta. Following the superior aspect of the left gastric artery, the coeliac trunk was located. Next complete dissection of all tissue layers covering the anterior and mediolateral celiac artery (including large nerve complexes and lymphatic vessels) was then performed (Fig. 2). Treatment success was defined as a complete release of the celiac artery with no remaining stenosis in postoperative DUS, improvement in symptoms (at least 50% decrease in symptomatic pain episodes, measured by 0–10 numeric pain rating scale) and a decreased use of analgesics of at least 50%.

### Statistical analysis

Data was analyzed using SPSS version 28 (IBM Corp., IBM SPSS Statistics, Chicago, IL). We described the baseline characteristics for the overall population and different techniques attainment levels using mean values and standard deviations for continuous variables. Mann–Whitney U test was performed, where appropriate



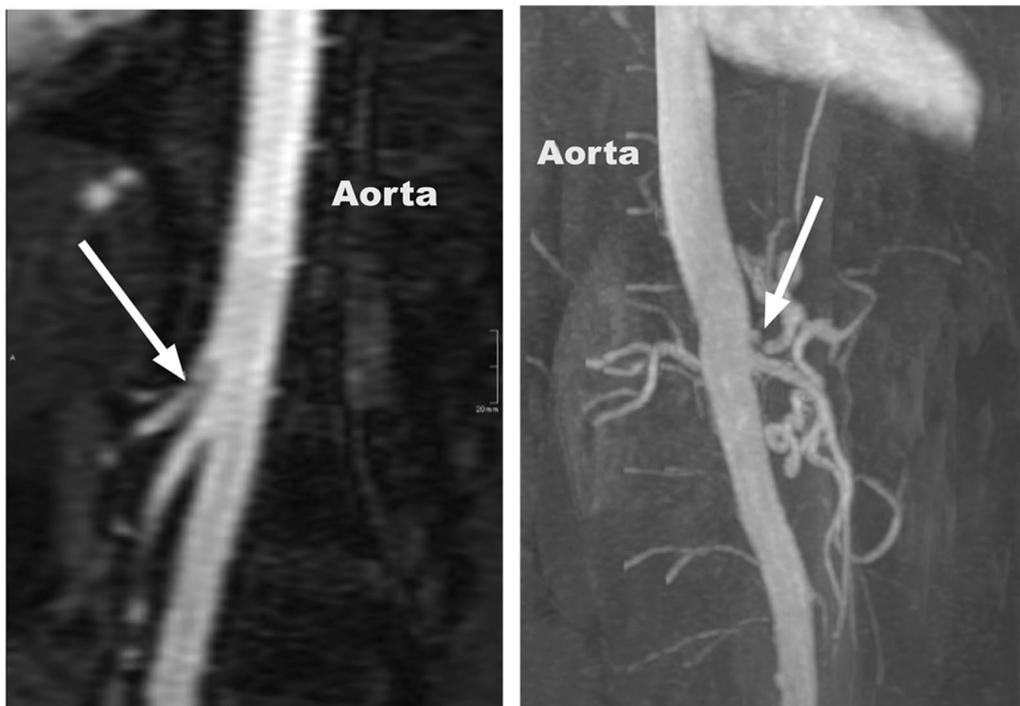

**Fig. 1** Computed tomography angiography (CTA) image (left) and 3D MRI reconstruction (right) showing celiac artery stenosis



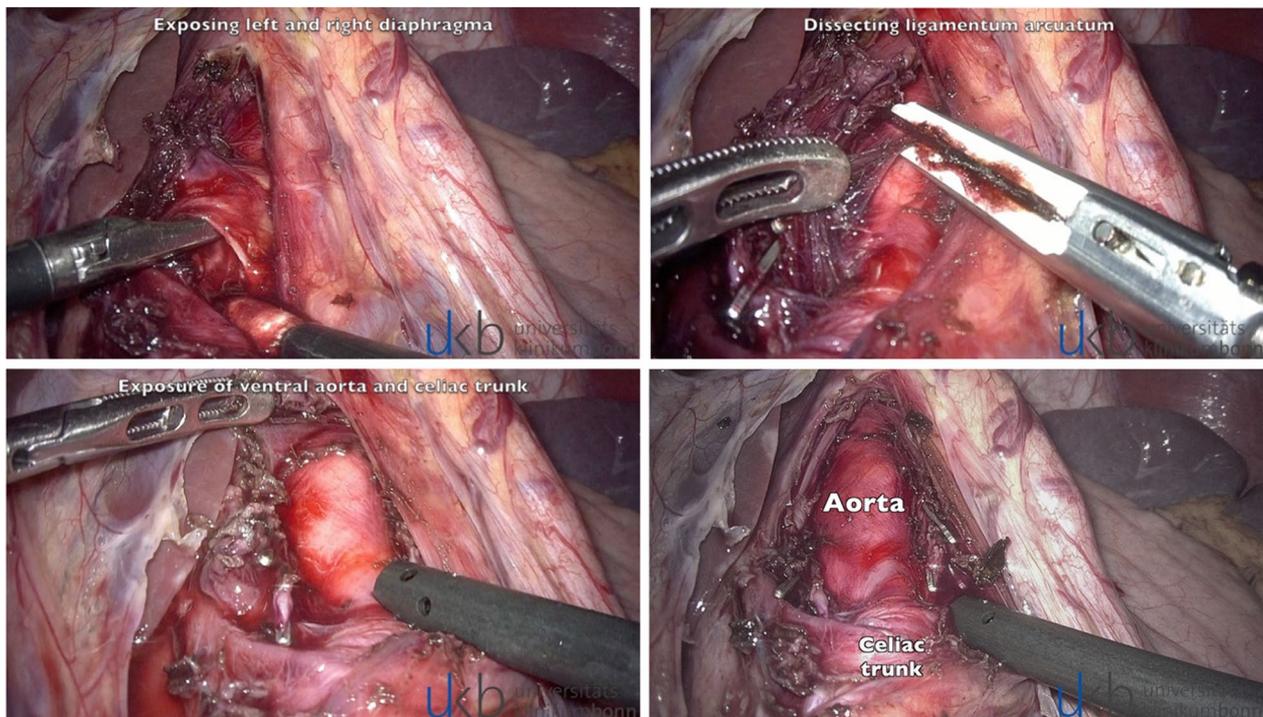

**Fig. 2** Surgical images. Exposing left and right diaphragm. Dissecting ligamentum arcuatum. Exposure of ventral aorta and celiac trunk

among groups two-sided p-values less than 0.05 were considered statistically significant.

## Results

### Patient characteristics

Mean age of patients (n=20) was 43.6 years (range: 19–73) of which 75% were females. Patient characteristics are shown in Table 1. Two patients (10%) required conversion to open surgery due to intraoperative bleeding. The mean length of the operation was 143 min (SD: 36.3). The average length of hospitalization was 8.3 days (range 5–12 days). The origin of the celiac artery was visually free of external strictures and no remaining stenosis was observed in postoperative DUS in 90%. Two patients (10%) required postoperative PTA due to persistent flow abnormalities and symptoms. Two patients (10%) suffered from postoperative paralytic ileus. The mean follow-up time was 21.2 months (range: 9–46 months).

### Correlation with postoperative outcome

Out of 20 operations, 12 patients (60%) had a relief of their symptoms and simultaneous decrease of analgetic use, while 8 patients had persistent symptoms (less than 50% decrease in symptomatic pain episodes and less than 50% decrease of analgetic use).

No clinical variable predicted the postoperative symptom relief (Table 1) despite coexisting mast cell activation

syndrome. Herein, MCAS correlated significantly with persistent symptoms after operation. Moreover, there was a trend that longer duration of symptoms before diagnosis and a lower BMI correlated with persistent symptoms ( $p=0.054$ ,  $p=0.063$ ), however it did not reach statistical significance. Moreover, the severity of stenosis on conventional imaging had no impact on treatment efficacy (Additional file 1: Table S1).

## Discussion

MALS is a rare disease (ORPHA: 293,208) that affects approximately 2 per 100,000 people, although the presence of significant celiac artery compression in cross sectional imaging is significantly higher and reaches up to 7% [22]. Due to its rarity, MALS remains understudied with missing large MALS trials. Only few studies with more than 20 patients exist and are displayed in Additional file 2: Table S2 [5, 23–28]. The vast majority of available literature consists of case studies. Given the nonspecific symptoms and the overlap with a wide range of gastrointestinal diseases, diagnosis is often delayed and made by exclusion of other pathologies. This delayed diagnosis may have a significant psychological and social impact on affected individuals. Preoperative patient selection is key for treatment success. However, no parameters identifying patients that will benefit most from surgical release have been defined yet. In one of the

**Table 1** Patient characteristics and postoperative outcome

	All groups	Symptom relief	Persistent symptoms	p value
Patients	20	12 (60%)	8 (40%)	
Age (mean)	38	38	37	0.938
Sex				1.0
Male	5 (25%)	3 (25%)	2 (25%)	
Female	15 (75%)	9 (75%)	6 (75%)	
BMI	21.1	21.9	19.8	0.063
Duration of symptoms before diagnosis (months)	45	29	68.9	0.054
Occlusion of arteria (%)	75	74	75	0.808
Operation				0.767
Laparoscopic	18 (90%)	11 (91.7%)	7 (87.5%)	
Open	2 (10%)	1 (8.3%)	1 (12.5%)	
Operation time (min)	162	153	174	0.563
Hospital stay (days)	8.3	8.25	8.4	0.938
Follow up time (months)	21.2	21.8	20.4	
Comorbidities				
Mast cell activation syndrome	7 (35%)	2 (18.2%)	5 (62.5%)	0.040
Cardiovascular risk factors	2 (10%)	1 (9.1%)	1 (12.5%)	

largest MALS cohorts (n=20) with excellent follow-up we show that patients with coexisting mast cell activation syndrome are less likely to benefit from operative MAL release, while all other parameters failed to predict surgical outcome.

Mast cell disorders are conditions in which mast cells are either increased in number, hyper-reactive, or both. A key feature in patients with MCAS is recurrent episodes of systemic anaphylaxis with a variable clinical phenotype affecting multiple organs, such as cardiovascular, dermatologic, respiratory and gastrointestinal system [29]. High levels of mast cell mediators are released during those episodes and respond to treatment with inhibitors or blockers of mast cell mediators. Symptoms significantly overlap with MALS and are typically of gastrointestinal nature including diarrhea, nausea with vomiting and crampy abdominal pain. Moreover, patients often present fluctuating patterns of symptoms, which depend on the tissue responses to mast cell mediators released both spontaneously and in response to trigger stimuli. Therefore, even after a negative gastrointestinal check-up (including endoscopy) MCAS symptoms might be interpreted as MALS symptoms in the presence of celiac artery stenosis and surgical treatment should be evaluated carefully.

A hallmark of MACS is the proneness for multiple allergies. Our data suggest that in suspected MALS patients, a history of multiple allergies should trigger MACS exclusion. Ultimately, the cause of each patient's symptoms and the response to treatment may vary, and

selection of patients who are most likely to respond to surgical MAL release may best be accomplished through a constellation of clinical and imaging findings. The heterogeneity of the disease leads to the problem of a difficult and lengthy diagnostic process. The diagnosis has to be made primarily based on clinical findings and diagnostic criteria consisting of some laboratory parameters and immunohistochemical findings in biopsies. Currently, two approaches to diagnose MCAS are discussed, termed Consensus-1- and Consensus-2-criteria [10, 30]. Following the Consensus-2 criteria, up to 17% of the German population are suspected to suffer from MCAS [31]. Due to the lack of knowledge about etiology and pathology, in combination with often unspecific clinical presentation, MCAS patients suffer from delayed diagnosis and misdiagnoses, often for decades. Further delay in access to effective, quality-of-life-improving treatment should therefore be prevented at all cost.

In our series there is a predominance of women with 75%, which is consistent with the described 3:1 female to male ratio in most studies [32]. The mean patient age in this study is slightly above the described age, between 18 and 30 years, which might correlate to the long lead time to diagnosis [32, 33]. Interestingly, lead time to diagnosis also seems to influence surgical outcome. Herein, median duration of symptoms is 48 months and above the published median of 15 months (range 2–240) in other series [7]. This might be due to the fact that 35% of patients in this study presented with MCAS, a gastrointestinal disorder that is often present with apparent irritable bowel

syndrome, dyspepsia and nausea, and is often diagnosed with significant delays [11, 12].

Our data show that the severity of stenosis on conventional imaging had no impact on treatment efficacy in accordance with recently published data [21]. This suggests that vascular compromise may not be the primary cause of pain in patients presenting with this syndrome and once again complicate patient selection for “successful” surgery. Future investigation incorporating the neurogenic basis of MALS pain, such as with diagnostic celiac ganglion blockade, would be helpful in further elucidating the enigmatic pathophysiologic process of MALS [5]. Moreover, we describe patients with persistent symptoms presented in trend with a longer duration of symptoms before MALS diagnosis. This might be due to neuropathic component that is suggested to lead to a chronic irritation of sympathetic pain fibers, splanchnic vasoconstriction and ischemia [5, 6].

Laparoscopic decompression was shown as an effective treatment for “true” MALS patients and can provide immediate symptomatic relief. Our series of patients experienced good outcomes, comparable to those reported in the literature. The laparoscopic approach is widely adopted owing to benefits such as shorter hospital stay, decreased time to feeding, smaller risk of postoperative complications, decreased blood loss and greater postoperative pain relief. Despite our single center experience and the treatment success, manipulation of tissue layer close to the celiac axis is associated with possible complications. Herein, we converted to an open approach due to intraoperative arterial bleeding in two patients.

These studies results are limited by its retrospective character conducted at a single institution and its small sample size. Nevertheless, our series is comparatively large with respect to the existing literature and reflects the low prevalence of MALS. Future registry-based studies are needed to compare long-term results of surgical celiac artery decompression and conservative therapy to confirm our findings and further define preclinical parameters that help to distinguish patients that would benefit from surgical release in order to develop evidence-based guidelines for the management of MALS.

## Conclusions

Overall, laparoscopic MAL release can provide immediate symptomatic relief. Selection of patients who are most likely to respond to surgical MAL release may best be accomplished through a constellation of clinical and imaging findings with an interdisciplinary team of gastroenterologists, radiologists and surgeons. In particular, MCAS should be considered and tested for in patients presenting with multiple allergies. Furthermore, surgical

treatment should be evaluated carefully in patients with co-existing mast cell activation syndrome.

## Supplementary Information

The online version contains supplementary material available at <https://doi.org/10.1186/s13023-023-02952-7>.

**Additional file 1. Table S1.** Imaging findings in CTA and DU.

**Additional file 2. Table S2.** Studies on the surgical outcome of celiac artery decompression in median arcuate ligament syndrome (MALS), with patient size of more and less than 20 patients.

## Acknowledgements

Not applicable

## Author contributions

AW wrote the manuscript, AS, JD and JA performed the statistical analysis, AK, MM and AB supervised the work and participated to the writing of the manuscript, FV, PL, MM and JK provided their expertise in the field of rare diseases. All authors read and approved the final manuscript.

## Funding

Open Access funding enabled and organized by Projekt DEAL. All authors declare they have no competing interests or financial ties to disclose.

## Availability of data and materials

The datasets generated and/or analyzed during the current study are not publicly available due to individual patient privacy and lack of consent but are available from the corresponding author on reasonable request.

## Declarations

### Ethics approval and consent to participate

Ethical approval was not required for our retrospective analysis of anonymized data. No written informed consent was given to the patients who were unidentifiable due to the anonymization. The study was conducted in accordance with the Declaration of Helsinki Ethical Principles and Good Clinical Practices.

### Consent for publication

Not applicable (see above).

### Competing interests

All authors declare they have no competing interests.

Received: 19 July 2022 Accepted: 10 October 2023

Published online: 23 October 2023

## References

- Loukas M, Pinyard J, Vaid S, Kinsella C, Tariq A, Tubbs RS. Clinical anatomy of celiac artery compression syndrome: a review. *Clin Anat*. 2007;20(6):612–7.
- Harjola PT. A rare obstruction of the coeliac artery. Report of a case. *Ann Chir Gynaecol Fenn*. 1963;52:547–50.
- Dunbar JD, Molnar W, Beman FF, Marable SA. Compression of the celiac trunk and abdominal angina. *Am J Roentgenol Radium Ther Nucl Med*. 1965;95(3):731–44.
- Goodall R, Langridge B, Onida S, Ellis M, Lane T, Davies AH. Median arcuate ligament syndrome. *J Vasc Surg*. 2020;71(6):2170–6.
- Weber JM, Boules M, Fong K, Abraham B, Bena J, El-Hayek K, Kroh M, Park WM. Median arcuate ligament syndrome is not a vascular disease. *Ann Vasc Surg*. 2016;30:22–7.

6. Bech FR. Celiac artery compression syndromes. *Surg Clin North Am.* 1997;77(2):409–24.
7. Cienfuegos JA, Estevez MG, Ruiz-Canela M, Pardo F, Diez-Caballero A, Vivas I, Bilbao JI, Martí-Cruchaga P, Zozaya G, Valentí V, Hernández-Lizoáin JL, Rotellar F. Laparoscopic treatment of median arcuate ligament syndrome: analysis of long-term outcomes and predictive factors. *J Gastrointest Surg.* 2018;22(4):713–21.
8. Molderings G, Homann J, Brettner S, Raithel M, Frieling T. Systemische Mastzellaktivierungserkrankung: Ein praxisorientierter Leitfaden zu Diagnostik und Therapie. *Dtsch med Wochenschr.* 2014;139(30):1523–38.
9. Afrin LB, Ackerley MB, Bluestein LS, Brewer JH, Brook JB, Buchanan AD, et al. Diagnosis of mast cell activation syndrome: a global “consensus-2.” *Diagnosis (Berl).* 2021;8(2):137–52.
10. Valent P, Akin C, Nedoszytko B, Bonadonna P, Hartmann K, Niedoszytko M, et al. Diagnosis, classification and management of mast cell activation syndromes (MCAS) in the era of personalized medicine. *IJMS.* 2020;21(23):9030.
11. Frieri M, Patel R, Celestin J. Mast cell activation syndrome: a review. *Curr Allergy Asthma Rep.* 2013;13(1):27–32.
12. Weinstock LB, Pace LA, Rezaie A, Afrin LB, Molderings GJ. Mast cell activation syndrome: a primer for the gastroenterologist. *Dig Dis Sci.* 2021;66(4):965–82.
13. Kazan V, Qu W, Al-Natour M, Abbas J, Nazzal M. Celiac artery compression syndrome: a radiological finding without clinical symptoms? *Vascular.* 2013;21(5):293–9.
14. Björck M, Koelemay M, Acosta S, Bastos Goncalves F, Kölbel T, Kolkman JJ, Lees T, Lefevre JH, Menyhei G, Oderich G, Esvs Guidelines Committee, Kolh P, de Borst GJ, Chakfe N, Debus S, Hinchliffe R, Kakkos S, Koncar I, SanddalLindholt J, Vega de Ceniga M. Editor’s Choice - Management of the Diseases of Mesenteric Arteries and Veins: Clinical Practice Guidelines of the European Society of Vascular Surgery (ESVS). *Eur J Vasc Endovasc Surg.* 2017;53(4):460–510.
15. Aswani Y, Thakkar H, Anandpara KM. Imaging in median arcuate ligament syndrome. *BMJ Case Rep.* 2015;2015(11):bcr2014207856.
16. Kirkpatrick ID, Kroeker MA, Greenberg HM. Biphasic CT with mesenteric CT angiography in the evaluation of acute mesenteric ischemia: initial experience. *Radiology.* 2003;229(1):91–8.
17. Mensink PB, van Petersen AS, Kolkman JJ, Otte JA, Huisman AB, Geelkerken RH. Gastric exercise tonometry: the key investigation in patients with suspected celiac artery compression syndrome. *J Vasc Surg.* 2006;44(2):277–81.
18. Berge ST, Safi N, Medhus AW, Ånonsen K, Sundhagen JO, Hisdal J, Kazmi SSH. Gastroscopy assisted laser Doppler flowmetry and visible light spectroscopy in patients with chronic mesenteric ischemia. *Scand J Clin Lab Invest.* 2019;79(7):541–9.
19. Patel MV, Dalag L, Weiner A, Skelly C, Lorenz J. Inability of conventional imaging findings to predict response to laparoscopic release of the median arcuate ligament in patients with celiac artery compression. *J Vasc Surg.* 2019;69(2):462–9.
20. Kim EN, Lamb K, Relles D, Moudgill N, DiMuzio PJ, Eisenberg JA. Median arcuate ligament syndrome-review of this rare disease. *JAMA Surg.* 2016;151(5):471–7.
21. Patel MV, Dalag L, Weiner A, Skelly C, Lorenz J. Inability of conventional imaging findings to predict response to laparoscopic release of the median arcuate ligament in patients with celiac artery compression. *J Vasc Surg.* 2019.
22. Foertsch T, Koch A, Singer H, Lang W. Celiac trunk compression syndrome requiring surgery in 3 adolescent patients. *J Pediatr Surg.* 2007;42(4):709–13.
23. Columbo JA, Trus T, Nolan B, Goodney P, Rzcuidlo E, Powell R, Walsh D, Stone D. Contemporary management of median arcuate ligament syndrome provides early symptom improvement. *J Vasc Surg.* 2015;62(1):151–6.
24. Fernstrum C, Pryor M, Wright GP, Wolf AM. Robotic surgery for median arcuate ligament syndrome. *JSLs.* 2020;24(2):e2020.00014.
25. Ho KKF, Walker P, Smithers BM, Foster W, Nathanson L, O’Rourke N, Shaw I, McGahan T. Outcome predictors in median arcuate ligament syndrome. *J Vasc Surg.* 2017;65(6):1745–52.
26. Khrucharoen U, Joo YY, Sanaiha Y, Finn JP, Jimenez JC, Dutton EP. Factors associated with symptomology of celiac artery compression and outcomes following median arcuate ligament release. *Ann Vasc Surg.* 2020;62:248–57.
27. Pather K, Kärkkäinen JM, Tenorio ER, Bower TC, Kalra M, DeMartino R, Colglazier J, Oderich GS. Long-term symptom improvement and health-related quality of life after operative management of median arcuate ligament syndrome. *J Vasc Surg.* 2021;73(6):2050–2058.e4.
28. van Petersen AS, Vriens BH, Huisman AB, Kolkman JJ, Geelkerken RH. Retroperitoneal endoscopic release in the management of celiac artery compression syndrome. *J Vasc Surg.* 2009;50(1):140–7.
29. Weiler CR, Austen KF, Akin C, Barkoff MS, Bernstein JA, Bonadonna P, Butterfield JH, Carter M, Fox CC, Maitland A, Pongdee T, Mustafa SS, Ravi A, Tobin MC, Vliagoftis H, Schwartz LB, AAAAI. Mast cell disorders committee work group report: mast cell activation syndrome (MCAS) diagnosis and management. *J Allergy Clin Immunol.* 2019;144(4):883–96.
30. Wirz S, Molderings GJ. A practical guide for treatment of pain in patients with systemic mast cell activation disease. *Pain Physician.* 2017;20(6):E849–61.
31. Molderings GJ, Brüss M, Raithel M, Wilken V, Hartmann K, Brockow K, et al. Systemische Mastozytose als Grund für chronische gastrointestinale Beschwerden: Praxisorientierte Hinweise zu Diagnostik und Therapie. *Dtsch Arztebl Int.* 2005;102.
32. Torres OJM, Gama-Filho OP, Torres CCS, Medeiros RM, Oliveira CMB. Laparoscopic treatment of Dunbar syndrome: a case report. *Int J Surg Case Rep.* 2017;37:230–2.
33. Gander S, Mulder DJ, Jones S, Ricketts JD, Soboleski DA, Justinich CJ. Recurrent abdominal pain and weight loss in an adolescent: celiac artery compression syndrome. *Can J Gastroenterol.* 2010;24(2):91–3.
34. Aschenbach R, Basche S, Vogl TJ. Compression of the celiac trunk caused by median arcuate ligament in children and adolescent subjects: evaluation with contrast-enhanced MR angiography and comparison with Doppler US evaluation. *J Vasc Interv Radiol.* 2011;4:556–61.
35. Baccari P, Civilini E, Dordoni L, Melissano G, Nicoletti R, Chiesa R. Celiac artery compression syndrome managed by laparoscopy. *J Vasc Surg.* 2009;50(1):134–9.

**Publisher’s Note**

Springer Nature remains neutral with regard to jurisdictional claims in published maps and institutional affiliations.

**Ready to submit your research? Choose BMC and benefit from:**

- fast, convenient online submission
- thorough peer review by experienced researchers in your field
- rapid publication on acceptance
- support for research data, including large and complex data types
- gold Open Access which fosters wider collaboration and increased citations
- maximum visibility for your research: over 100M website views per year

**At BMC, research is always in progress.**

Learn more [biomedcentral.com/submissions](https://biomedcentral.com/submissions)

